

## Images in Clinical Hematology

# Malaria, the role of the blood smear – a case report



Marco P. Barros Pinto   \*

Hospital de Santa Maria – Centro Hospitalar Universitário Lisboa Norte, EPE, Lisbon, Portugal

### ARTICLE INFO

#### Article history:

Received 4 July 2018

Accepted 27 October 2018

Available online 16 February 2019

A 28-year-old woman arriving from Africa came to the hospital presenting with fever, sweat and chills twice a day during the preceding week. The complete blood count showed a severe thrombocytopenia ( $47 \times 10^9/L$  ( $150\text{--}450 \times 10^9/L$ )). In the clinical chemistry tests the following alterations were found: ALT 124 U/L (0–33 U/L), AST 99 U/L (0–32 U/L), LDH 374 U/L (100–250 U/L), GGT 165 U/L (0–40 U/L) and CRP 2.66 mg/dL (<5 mg/dL). The leakage of parenchymal (transaminases) and membranous (GGT) enzymes into the circulation is due to the infection of liver cells by the sporozoite form of *Plasmodium*, which can cause hepatic congestion, sinusoidal blockage, and cellular inflammation. Transaminases increase with an increase in malaria parasite density. Thrombocytopenia emerges as a predictor of malaria.

The peripheral blood smear showed the presence of merozoites outside erythrocytes (Figure 1A); trophozoites (Figure 1B – band form); schizonts (Figure 1C – rosette pattern) and gametocytes (Figure 1D) of *Plasmodium malariae*.

In endemic countries, the precise and timely diagnosis of malaria plays a capital role in the timely treatment and overcoming of the risks of fatal outcomes. The peripheral blood smear is a simple technique that, within a few hours of blood collection, can show if *Plasmodium* is present and in most cases

allows for the identification of the species involved.<sup>1</sup> It also provides an estimate of parasite density.<sup>1</sup> If the clinical suspicion is substantial and the parasite is undetectable in the first blood smear, it must be repeated every 12–24 h for a total of three sets.<sup>2</sup> If all three sets are negative, this diagnosis may be ruled out.

The malaria parasite life cycle involves two hosts, an insect (e.g. female of the mosquito *Anopheles*) and a vertebrate (e.g. humans).

In humans, when the female insect (in which the sexual cycle occurs) takes a blood meal, gametocytes are ingested from the infected person. A human being (in whom the asexual cycle occurs) is infected when the infected female insect injects sporozoites into the host during a blood meal.

In humans, the major agents of malaria are *P. malariae*, *Plasmodium falciparum*, *Plasmodium vivax*, *Plasmodium ovale* and *Plasmodium knowlesi*.<sup>3</sup> The parasite forms, trophozoites, merozoites and gametocytes, can be found in blood, and the schizonts can be found in the blood and liver.

Treatment with Atovaquone/Proguanil Hydrochloride (1000 mg/400 mg sid) for three days was effective, and the patient returned to her country already recovered from the disease.

\* Correspondence to: Hospital de Santa Maria (SPC) – Centro Hospitalar Universitário Lisboa Norte, EPE, 1649-035 Lisbon, Portugal.

E-mail address: [marcopinto@chln.min-saude.pt](mailto:marcopinto@chln.min-saude.pt)

<https://doi.org/10.1016/j.htct.2018.10.007>

2531-1379/© 2019 Associação Brasileira de Hematologia, Hemoterapia e Terapia Celular. Published by Elsevier Editora Ltda. This is an open access article under the CC BY-NC-ND license (<http://creativecommons.org/licenses/by-nc-nd/4.0/>).



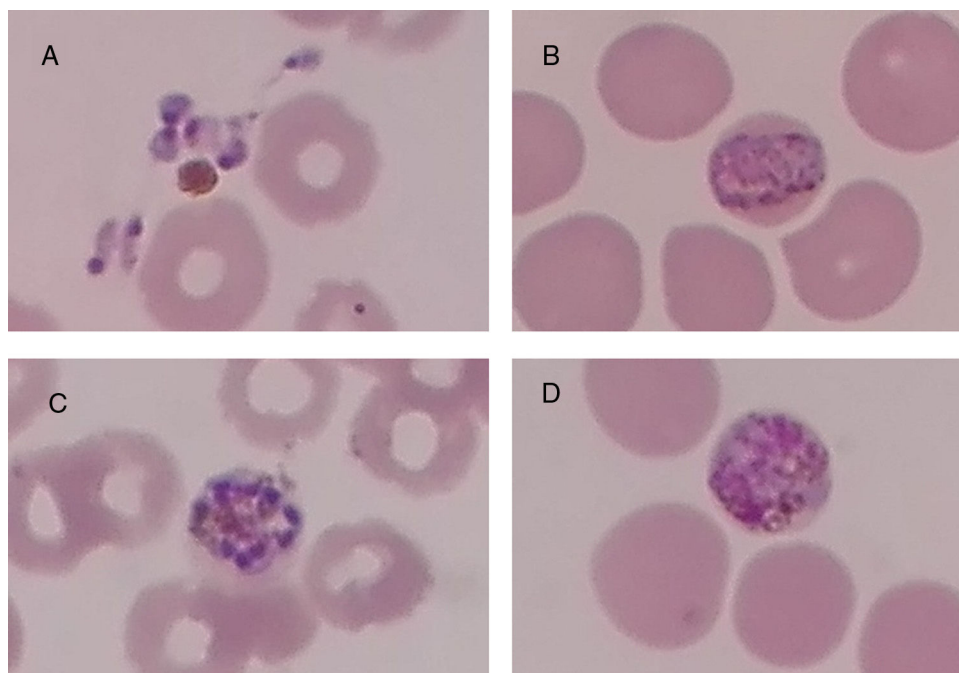

**Figure 1 – “Peripheral blood smear (thin film) of the patient”.**

---

### Conflicts of interest

The author declares no conflicts of interest.

### REFERENCES

---

1. Bain BJ, Bates I, Laffan MA, Lewis SM. Dacie and Lewis practical haematology. 12th ed. Elsevier; 2017. p. 101–7.
2. Bailey JW, Williams J, Bain BJ, Parker-Williams J, Chiodini PL. Guideline: the laboratory diagnosis of malaria. *Br J Haematol*. 2013;163(5):573–80.
3. Snow RW, Gilles HM. The epidemiology of malaria. In: Warrell DA, Gilles HM, editors. *Essential malariaology*. 4th ed. London: Arnold; 2002. p. 85–106.