

Case Report

Concomitant monoclonal B-cell lymphocytosis (MBL) and CD5[−]/CD10[−] mature B-cell neoplasm

Daniel Mazza Matos  *

Centro de Hematologia e Hemoterapia do Ceara, (HEMOCE), Fortaleza, CE, Brazil

ARTICLE INFO

Article history:

Received 28 June 2022

Accepted 14 October 2022

Available online xxx

Introduction

Overall, mature B-cell neoplasms with more than one malignant cell population represents less than 5% of B-cell diseases.¹ Though a well-recognized phenomenon, the clinical implications of some combinations of mature B-cell neoplasms have not been determined yet.

Hence, with the goal to draw attention to this fact, while also emphasizing the role of a detailed blood smear analysis as a tool for indicating the presence of two or more distinct cell populations, here we describe a patient with concomitant monoclonal B-cell lymphocytosis (MBL) and CD5[−]/CD10[−] mature B-cell neoplasm.

Case report

A 65-year-old man was referred to our laboratory with a request for an immunophenotyping of peripheral blood.

* Corresponding author at: Flow Cytometry Section, Cell Processing Center (CPC); Centro de Hematologia e Hemoterapia do Ceara, (HEMOCE), Avenida José Bastos, 3390, Fortaleza, CE, 60431-086, Brazil.

E-mail address: dmazza@alumni.usp.br

<https://doi.org/10.1016/j.htct.2022.10.004>

2531-1379/© 2022 Associação Brasileira de Hematologia, Hemoterapia e Terapia Celular. Published by Elsevier España, S.L.U. This is an open access article under the CC BY-NC-ND license (<http://creativecommons.org/licenses/by-nc-nd/4.0/>).

Unfortunately, we did not receive any clinically relevant information, except that the patient was asymptomatic. The blood smear revealed two different populations of lymphoid cells: a small one, characterized by a nucleus with clumped and homogeneous chromatin, and a scanty cytoplasm; and a larger one, whose nucleus showed more dispersed chromatin, and more abundant blue-pale cytoplasm (Figure 1).

For the immunophenotypic analysis by flow cytometry, the following panel of antibodies (clones in brackets) was used: CD2 FITC (RPA-2.10), CD3 PerCP-Cy5.5 (UCHT1), CD4 PE (L200), CD5 APC (UCHT2), CD8 FITC (SK1), CD10 FITC (J5), CD11c PE (3.9), CD19 PerCP-Cy5.5 (HIB19), CD20 FITC (2H7), CD22 FITC (S-HCL1), CD23 PE (EBVCS-5), CD24 PE (ML5), CD25 PE (M-A25), CD34 PE (8G12), CD38 APC (HIT2), CD43 FITC (1G10), CD45 APC (HI30), CD58 FITC (1C3), CD79b PE (CB3-1), CD81 FITC (J5-81), CD103 FITC (Ber-ACT8), CD123 PerCP-Cy5.5 (7G3), CD200 PE (MRC OX-104), FMC7 FITC (FMC7), HLA-DR FITC (L243), IgM FITC (F0058), kappa FITC (G20-193), kappa PE (R0436), lambda FITC (F0435), and lambda PE (JDC-12). A total of 50.000 events was acquired per tube.

The immunophenotyping corroborated the presence of two distinct cell populations which were visualized in the blood smear: 'green' (FSC^{very low}, SSC^{very low}) and 'red' (FSC^{intermediate}, SSC^{low}) (Figure 2A). Both populations were negative for CD2, CD3, CD4, CD8, CD10, CD34, CD103, CD123, and FMC7.

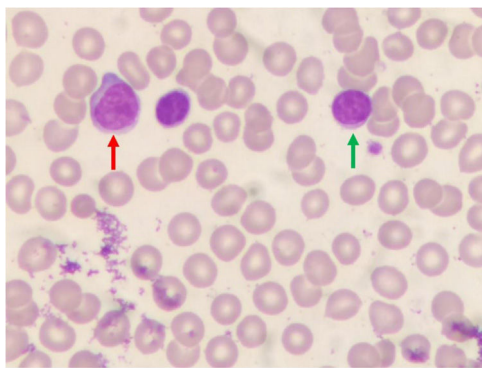

Figure 1 – Cytological findings of the patient's blood smear. Two morphologically different populations of lymphoid cells (green and red arrows) are identified (Leishman stain; x 100 objective).

The 'green' population was characterized by CD5⁺, CD19⁺, and kappa^{low} light-chain restriction (Figure 2B, C). It was also CD11c⁺, CD20^{moderate}, CD22^{low}, CD23⁺, CD43⁺, CD58^{partial}, CD79b^{low}, CD200^{moderate}, and HLA-DR⁺ (Figure 2 D, E, F, G, H), and also CD24⁺, CD25^{partial}, CD38⁺, CD45^{bright}, CD81⁺, and IgM⁺ (data not shown). The absolute B-cell count was $6.3 \times 10^9/L$. The diagnosis of CD5⁺/CD10⁺ mature B-cell neoplasm was made. Based on the cytomorphological and immunophenotypic findings, it was not possible to exclude the diagnosis of lymphoplasmacytic lymphoma or marginal zone lymphomas.² However, there were not enough subsidies to determine a specific diagnosis.

On the other hand, the 'red' population was CD5⁺, CD19⁺, and kappa^{moderate} light-chain restriction (Figure 2B, C). It was also CD11c⁺, CD20^{moderate}, CD22^{low}, CD23⁺, CD43⁺, CD58⁺, CD79b^{low}, CD200^{bright}, and HLA-DR⁺ (Figure 2 D, E, F, G, H), and also CD24⁺, CD25⁺, CD38⁺, CD45^{bright}, CD81⁺, IgM⁺ (data not shown). The absolute B-cell count was $2.7 \times 10^9/L$, which is

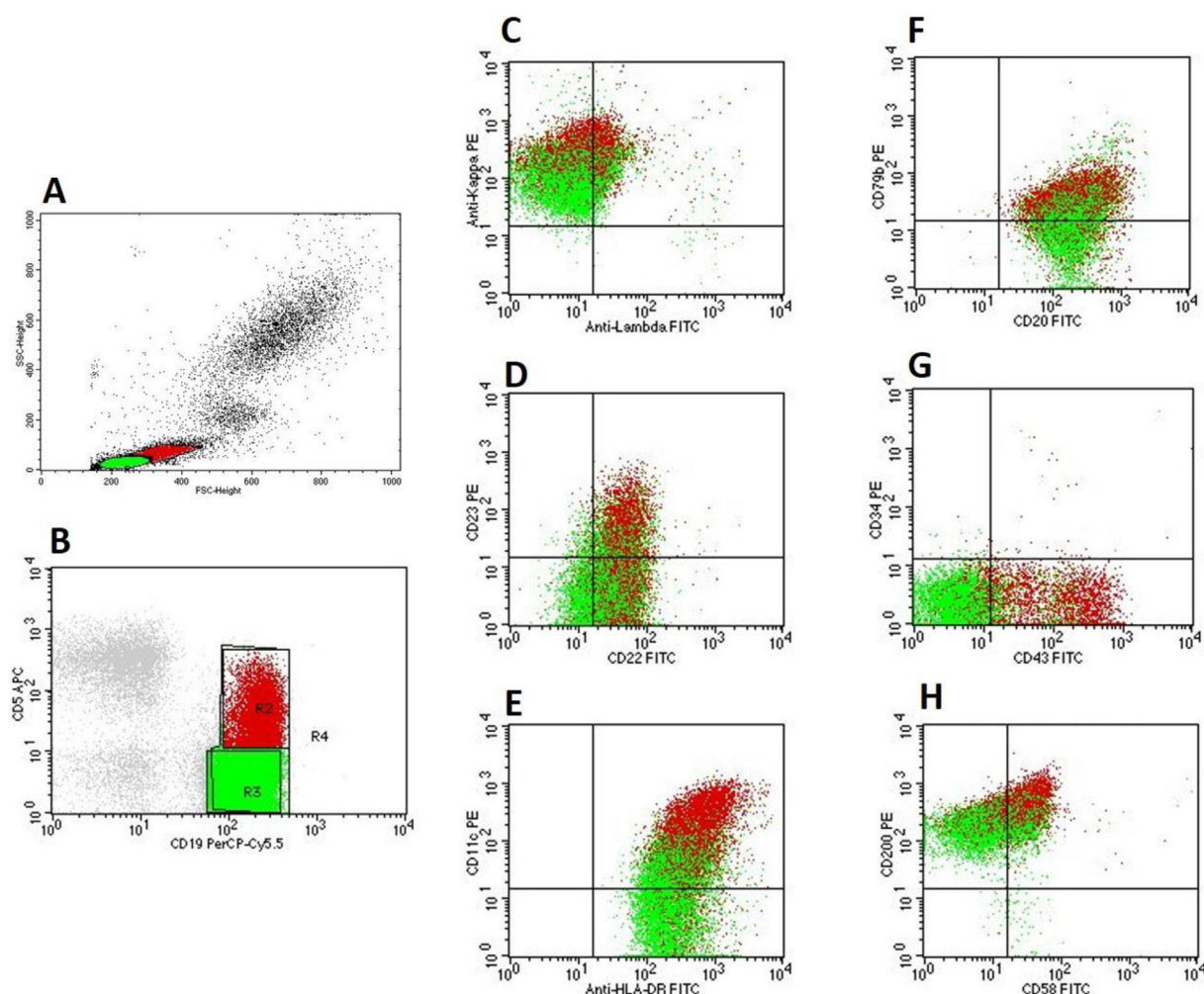

Figure 2 – Flow cytometry findings of the patient's blood. A: Flow cytometry's physical parameters (FSC and SSC) show two different populations of lymphoid cells: 'green' (FSC^{very low}, SSC^{very low}) and 'red' (FSC^{intermediate}, low SSC^{low}). B: 'Green' B-cells: CD5⁺/CD19⁺ and 'red' B-cells: CD5⁺/CD19⁺. C: Kappa light-chain restriction of 'green' (kappa^{low}) and 'red' (kappa^{moderate}) B-cells. D, E, F, G, H: 'Green' B-cells were CD11c⁺, CD20^{moderate}, CD22^{low}, CD23⁺, CD34⁺, CD43⁺, CD58^{partial}, CD79b^{low}, CD200^{moderate}, and HLA-DR⁺; 'red' B-cells were CD11c⁺, CD20^{moderate}, CD22^{low}, CD23⁺, CD34⁺, CD43⁺, CD58⁺, CD79b^{low}, CD200^{bright}, and HLA-DR⁺.

characteristic of CLL/SLL-type monoclonal B-cell lymphocytosis (MBL) (Matutes' score 4).²

Significantly, there is a possibility that this case could be an example of a CD5⁺/CD10⁺ B-cell neoplasm with a 'low burden' CLL-like subclone, instead of a concomitant CD5⁺/CD10⁺ mature B-cell neoplasm and CLL/SLL-type MBL.¹ To prove real biclonality, it would be important to show that the two populations described were cytogenetically and/or molecularly unrelated, which could be accomplished by the use of FISH and/or PCR for immunoglobulin heavy chain gene (IGHV) rearrangements, respectively.¹ Unfortunately, those tests were not done. However, it is important to take in account that there are some biclonal B-cell diseases which show only one IGHV subtype.³ Ultimately, it seems to us that the presence of two cytomorphologically different populations of lymphoid cells with such a distinct immunophenotype when compared to each other, points to two unrelated mature B-cell neoplasms in co-existence.

Comments

This case highlights the importance of a detailed review of the cytomorphological aspects of the blood smear as a guide for the immunophenotypic study. In fact, the presence of two cytomorphologically distinct types of lymphoid cells was suggestive of more than one immunophenotypically aberrant population.

Furthermore, concerning CLL-like MBL patients with more than one B-cell clone, the incidence was found to be approximately 13% in low-count MBL and 23% in CLL/SLL-type MBL.⁴ As we have previously shown, while low-count MBL is probably just a 'sign' of immune senescence – being the progression of low-count MBL to CLL/SLL-type MBL and CLL extremely rare –⁵ CLL/SLL-type MBL evolves to CLL requiring therapy at a rate of 1% to 2% per year.⁶ Substantially, this can be the result of several immune imbalances associated with and/or caused by CLL/SLL-type MBL, as those seen in B-cells,⁷ T-cells,^{7,8} chromosomes,⁹ genes,¹⁰ micro-RNAs,¹¹ and telomere length.¹²

Thus, what is the clinical significance of the concomitant association of CLL/SLL-type MBL and mature B-cell neoplasms? The simple and direct answer is that, at present, we simply do not know. However, given that preliminary data show that a higher percentage of CLL cases requiring early treatment was found among patients with a CLL clone associated with non-CLL clone (as compared with monoclonal CLL patients),^{1,3} it is reasonable to ask if CLL/SLL-type MBL patients with concomitant mature B-cell neoplasms, as we found in the present case, are more prone to progression to CLL requiring therapy than single-clone MBL patients.

As other problematic questions related to MBL (as, for example, the role of prognostic factors and the implications of MBL in transplant donors), the issue concerning the co-presence of CLL/SLL-type MBL and mature B-cell neoplasms should be included in the roll of unresolved queries of MBL.

Author contribution

D.M.M performed flow cytometry analysis, reviewed the literature, and wrote the manuscript.

Ethics statement

Not applicable: single case report.

Conflicts of interest

The author reports no conflict of interest.

Acknowledgements

This case was diagnosed while I was the medical scientific advisor and the coordinator of the Flow Cytometry Section of the Clementino Fraga Laboratory (Fortaleza, CE, Brazil). For all the support, I am grateful to that institution.

REFERENCES

1. Sanchez ML, Almeida J, Gonzalez D, et al. Incidence and clinical characteristics of leukemic B-cell chronic lymphoproliferative disorders with more than one B-cell clone. *Blood*. 2003;102(8):2994–3002.
2. Alaggio R, Amador C, Anagnostopoulos I, et al. The 5th edition of the World Health Organization classification of haematolymphoid tumours: lymphoid neoplasms. *Leukemia*. 2022;36(7):1720–48.
3. Kern W, Bacher U, Schnittger S, et al. Flow cytometric identification of 76 patients with biclonal disease among 5523 patients with chronic lymphocytic leukaemia (B-CLL) and its genetic characterization. *Br J Haematol*. 2014;164(4):565–9.
4. Henriques A, Rodríguez-Caballero A, Criado I, et al. Molecular and cytogenetic characterization of expanded B-cell clones from multiclonal versus monoclonal B-cell chronic lymphoproliferative disorders. *Haematologica*. 2014;99(5):897–907.
5. Matos DM, Furtado FM, Falcão RP. Monoclonal B-cell lymphocytosis in individuals from sporadic (non-familial) chronic lymphocytic leukemia families persists over time, but does not progress to chronic B-cell lymphoproliferative diseases. *Rev Bras Hematol Hemoter*. 2015;37(5):292–5.
6. Strati P, Shanafelt TD. Monoclonal B-cell lymphocytosis and early-stage chronic lymphocytic leukemia: diagnosis, natural history, and risk stratification. *Blood*. 2015;126(4):454–62.
7. Hauswirth AW, Almeida J, Nieto WG, et al. Monoclonal B-cell lymphocytosis (MBL) with normal lymphocyte counts is associated with decreased numbers of normal circulating B-cell subsets. *Am J Hematol*. 2012;87(7):721–4.
8. Matos DM, Ismael SJ, Scrideli CA, et al. Monoclonal B-cell lymphocytosis in first-degree relatives of patients with sporadic (non-familial) chronic lymphocytic leukaemia. *Br J Haematol*. 2009;147(3):339–46.
9. Rawstron AC, Bennett FL, O'Connor SJ, et al. Monoclonal B-cell lymphocytosis and chronic lymphocytic leukemia. *N Engl J Med*. 2008;359(6):575–83.
10. McCarthy BA, Yancopoulos S, Tipping M, et al. A seven-gene expression panel distinguishing clonal expansions of pre-leukemic and chronic lymphocytic leukemia B cells from normal B lymphocytes. *Immunol Res*. 2015;63(1-3):90–100.
11. Furtado FM, Scheucher PS, Santana BA, et al. Comparison of microRNA expression in high-count monoclonal B-cell lymphocytosis and Binet A chronic lymphocytic leukemia. *Rev Bras Hematol Hemoter*. 2017;39(3):237–43.
12. Furtado FM, Scheucher PS, Santana BA, et al. Telomere length analysis in monoclonal B-cell lymphocytosis and chronic lymphocytic leukemia Binet A. *Braz J Med Biol Res*. 2017;50(5):e6019.