

Case report

Cutaneous granulomatous reaction as the first manifestation of Hodgkin's lymphoma



Catarina Moreira^{a,b,*}, Elisabete Rios^a, Teresa Baudrier^a, Filomena Azevedo^a

^a Centro Hospitalar São João, Porto, Portugal

^b Faculdade de Medicina da Universidade do Porto (FMUP), Porto, Portugal

ARTICLE INFO

Article history:

Received 18 September 2016

Accepted 7 November 2016

Available online 28 December 2016

Introduction

In patients with a subjacent malignancy, the development of non-infectious granulomas at sites where there is no evidence of malignant involvement is a well-recognized phenomenon but the participation of the skin is rare.

Case report

A 33-year-old male was referred to our department with a three-month history of weakness, nonproductive cough and asymptomatic skin lesions of both legs. His medical history included asthma that was medicated with montelukast, budesonide and formoterol. A physical examination showed confluent erythematous annular plaques, circumferentially distributed on both legs and associated with edema (Figure 1). No hepatomegaly, splenomegaly nor lymphadenopathy were palpable.

A biopsy specimen of a cutaneous plaque revealed a lymphohistiocytic infiltrate with a non-necrotizing granulomatous pattern involving the dermis and subcutaneous tissue

(Figure 2). No atypical cells or the presence of foreign bodies was observed. Tests for bacteria, acid-fast organisms and fungi were negative. Bacterial, fungal and mycobacterial cultures of the skin and polymerase chain reaction to detect *Mycobacterium tuberculosis*, *Candida albicans* and *Aspergillus fumigatus* in cutaneous specimens were all negative.

Laboratory tests showed mild anemia (hemoglobin 12.4 g/dL; normal range: 13.0–18.0), relative neutropenia (14.8%; normal range: 53.8–69.8%) and lymphocytosis (71.8%; normal range: 25.3–47.3%) and an increased angiotensin-converting enzyme level (81 U/L; normal range: <52 U/L). Renal and hepatic profiles, and serum and urinary calcium levels were all normal. Serological tests for HIV, hepatitis B and C virus, syphilis and Lyme disease were negative.

In order to exclude systemic sarcoidosis, a chest radiography, ophthalmologic examination, lung function tests and electrocardiogram were performed none of which identified any relevant abnormality.

The patient also underwent gallium scintigraphy, which revealed increased uptake of the radioactive agent in the right lower quadrant of the abdomen, suggestive of retroperitoneal adenopathic conglomerates. Excisional biopsy of an

* Corresponding author at: Department of Dermatology and Venereology, Centro Hospitalar São João, EPE, Alameda Prof. Hernani Monteiro, 4200-319 Porto, Portugal.

E-mail address: cat.moreira@icloud.com (C. Moreira).

<http://dx.doi.org/10.1016/j.bjhh.2016.11.004>

1516-8484/© 2016 Associação Brasileira de Hematologia, Hemoterapia e Terapia Celular. Published by Elsevier Editora Ltda. This is an open access article under the CC BY-NC-ND license (<http://creativecommons.org/licenses/by-nc-nd/4.0/>).

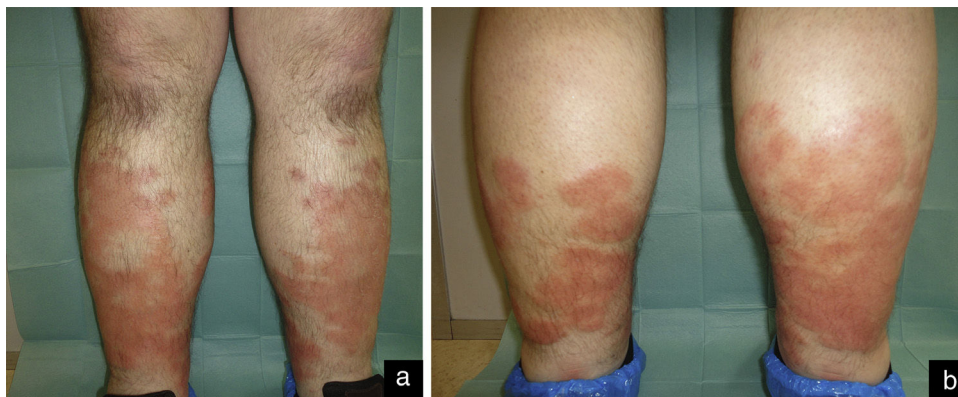

Figure 1 – Anterior (a) and posterior (b) aspects of lower limbs at presentation. Confluent erythematous annular plaques circumferentially distributed on both legs and associated with bilateral edema.

abdominal lymph node was performed. Microscopic examination showed a polymorphous infiltrate of lymphocytes, histiocytes, eosinophils and large atypical cells with the appearance of Reed-Sternberg cells in ill-defined nodules separated by fibrous bands. Immunohistochemical stains showed that large atypical cells were positive for CD30 and negative for CD45, CD20, CD3, CD15 and CD68. Small lymphocytes were mainly T cells (CD3⁺), although some B cells (CD20⁺) were also observed. Immunostaining of CD68 confirmed the presence of an abundant population of macrophagic cells. The diagnosis of classical Hodgkin's lymphoma, nodular sclerosing subtype, was established.

After staging, the patient began an adriamycin, bleomycin, vinblastine, dacarbazine (ABVD) chemotherapy regimen. Partial remission of the hematologic malignancy and regression of the cutaneous lesions were observed after four cycles of treatment (Figure 3).

Discussion

It is well known that patients with malignant tumors develop non-infectious granulomas in non-involved organs.^{1,2} Lymph

nodes, the liver and spleen are the organs most frequently affected with skin involvement being a rare phenomenon.

In 1986, Brincker described the occurrence of sarcoid reactions in 4.4% of carcinomas, in 13.8% of patients with Hodgkin's disease, and in 7.3% of cases of non-Hodgkin lymphomas.³ He claimed an association between sarcoidosis and malignant lymphoproliferative disease and proposed the existence of a sarcoidosis-lymphoma syndrome.³ The term "sarcoidosis-lymphoma" however, is not always appropriate as many patients only exhibit sarcoid-like tissue reactions with clinical or laboratory evidence insufficient for diagnosing sarcoidosis.^{4,5} In fact, in the case we present, despite the presence of cutaneous sarcoid-type granulomas and an elevated angiotensin-converting enzyme, no other systemic manifestations of sarcoidosis were detected.

Although the few reported cutaneous histologic features are mostly those of sarcoid-type non-caseating granulomas, other features, such as tuberculoid and palisaded granulomas, have been described.⁶

The exact cause of granulomatous reactions in systemic lymphomas needs to be clarified. Some authors consider that these reactions are caused by antigenic factors derived from the tumor cells.^{1,7} Others suggest mechanisms that include reactions to foreign bodies or against unidentified

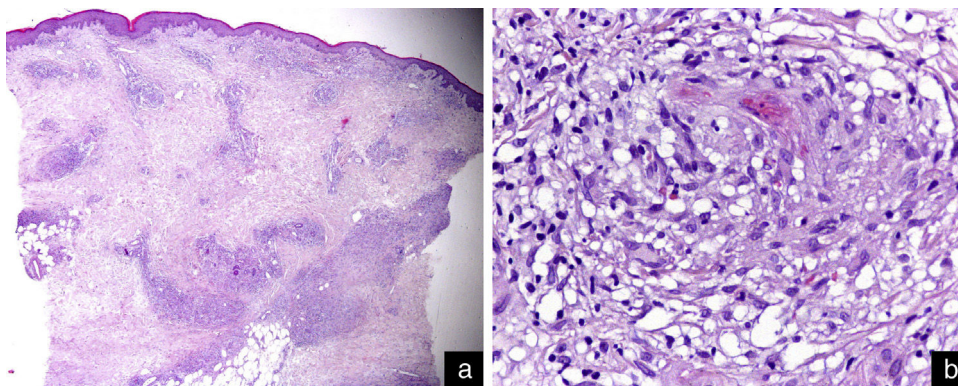

Figure 2 – Histopathological findings. (a) Lymphohistiocytic infiltrate with a non-necrotizing granulomatous pattern involving the dermis and subcutaneous tissue (hematoxylin-eosin stain: original magnification ×20). (b) Detail of a cutaneous granuloma (hematoxylin-eosin stain: original magnification ×400).



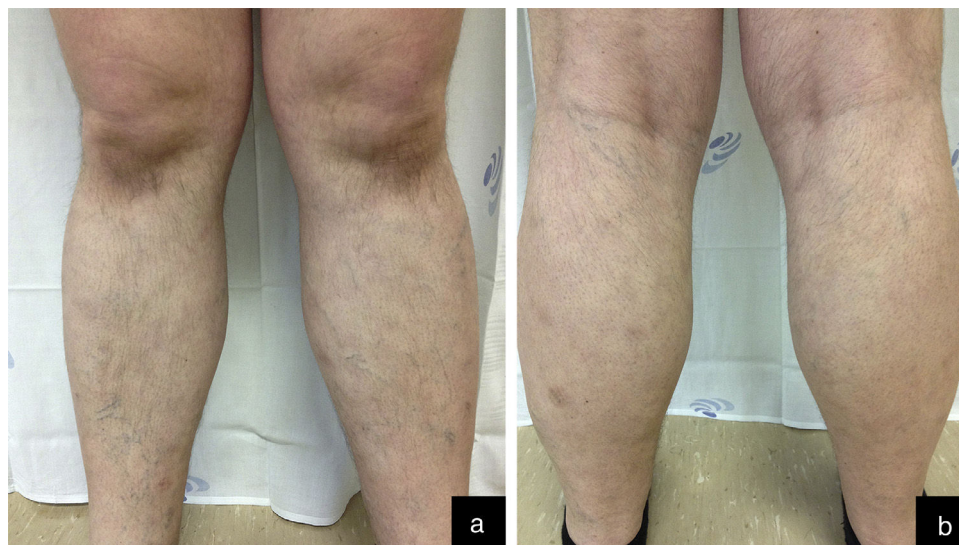

Figure 3 – Anterior (a) and posterior (b) aspects of lower limbs after four cycles of chemotherapy. Regression of cutaneous lesions.

opportunistic microorganisms, or reactions to chemotherapy or to the contrast media used in tumor staging.^{4,8} In our patient, neither the presence of foreign bodies nor opportunistic infections were identified, and, in the lack of a temporal correlation between the onset of skin lesions and chemotherapy or imaging tests, there is no support as to a triggering role of these factors.

Mainly due to the paucity of published cases, the prognostic implications of cutaneous granulomas in the setting of systemic malignancies remain unclear. It has been hypothesized that, as they serve as a host-protective response against the tumor, the granulomas would be a good prognostic indicator, although, some cases describing an aggressive course of the disease, contradict this claim.^{4,9}

We describe a patient who presented with a non-necrotizing granulomatous skin reaction, without evidence of malignancy, and, in whom the complementary study diagnosed Hodgkin's lymphoma. Other causes of cutaneous granulomas were excluded. Chemotherapy led to partial remission of the tumor and resolution of cutaneous lesions, suggesting a narrow relationship between the skin reaction and systemic malignancy. We stress that the possibility of systemic lymphoma should be considered in patients presenting with non-infectious granulomatous skin reactions in the absence of a better explanation.

Conflicts of interest

The authors declare no conflicts of interest.

REFERENCES

1. Brincker H. Sarcoid reactions and sarcoidosis in Hodgkin's disease and other malignant lymphomata. *Br J Cancer*. 1972;26(2):120-3.
2. Leatham EW, Eeles R, Sheppard M, Moskovic E, Williams MP, Horwich A, et al. The association of germ cell tumours of the testis with sarcoid-like processes. *Clin Oncol (R Coll Radiol)*. 1992;4(2):89-95.
3. Brincker H. Sarcoid reactions in malignant tumours. *Cancer Treat Rev*. 1986;13(3):147-56.
4. Farrell AM, Henry K, Woodrow D, Francis N, Newlands ES, Mitchell DN, et al. Cutaneous granulomas associated with high-grade T-cell non-Hodgkin's lymphoma. *Br J Dermatol*. 1999;140(1):145-9.
5. Yukawa M, Satoh T, Takayama K, Yokozeki H. Cutaneous sarcoid reaction in a patient with bladder cancer. *Eur J Dermatol*. 2010;20(2):235.
6. Rongioletti F, Cerroni L, Massone C, Basso M, Ciambellotti A, Rebora A. Different histologic patterns of cutaneous granulomas in systemic lymphoma. *J Am Acad Dermatol*. 2004;51(4):600-5.
7. Kurata A, Terado Y, Schulz A, Fujioka Y, Franke FE. Inflammatory cells in the formation of tumor-related sarcoid reactions. *Hum Pathol*. 2005;36(5):546-54.
8. Cantwell AR Jr. Variably acid-fast bacteria in a rare case of coexistent malignant lymphoma and cutaneous sarcoid-like granulomas. *Int J Dermatol*. 1982;21(2):99-106.
9. Diette KM, Caro WA, Roenigk HH Jr. Malignant lymphoma presenting with cutaneous granulomas. *J Am Acad Dermatol*. 1984;10 5 Pt 2:896-902.