

Revista Brasileira de Hematologia e Hemoterapia Brazilian Journal of Hematology and Hemotherapy

www.rbhh.org

Images in Clinical Hematology

Mycobacterium leprae in bone marrow



Leonardo Rodrigues de Oliveira*, André Luiz Maltos

Universidade Federal do Triângulo Mineiro (UFTM), Uberaba, MG, Brazil

ARTICLE INFO

Article history: Received 4 March 2014 Accepted 17 March 2014 Available online 29 May 2014

The case of a 54-year-old man, who was referred to evaluate a consumptive syndrome with anemia and fever of unknown origin, is reported. A physical examination revealed madarosis, nodular lesions on the ears, nasal soft tissue collapse, subcutaneous nodules on arms and generalized lymphadenopathy. Laboratory tests showed anemia (Hb 8.8 g/dL, mean corpuscular volume 82.4 fL, mean corpuscular hemoglobin 24.5 pg), normal reticulocyte count (0.5%), thrombocytosis (482×10^9 /L), normal serum ferritin (268 ng/mL) and elevated C-reactive protein (124 mg/L). Serologies (viral hepatitis and human immunodeficiency virus) were non-reagent. Lepromatous leprosy was confirmed by staining for acidfast bacilli using samples from the ear and subcutaneous nodules and bone marrow smears. Bone marrow was hypercellular with myeloid hyperplasia (myeloid-erythroid ratio 7:1) but without dysplasia. Mycobacterium leprae was detected lying free and in foamy histiocytes named Virchow cells (Figures 1 and 2).^{1,2} A multidrug therapeutic regimen (clofazimine, dapsone, rifampicin) was established with progressive improvement.

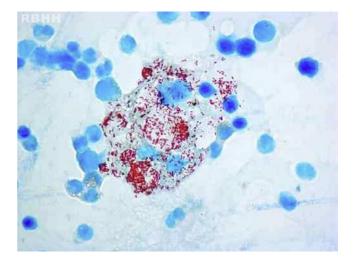

Figure 1 – Large cells (histiocytes) with their abundant cytoplasm filled with acid-fast bacilli (Mycobacterium leprae) in bone marrow (Ziehl-Neelsen stain) magnification 1000×.

E-mail address: leonardorodoli@hotmail.com (L.R. de Oliveira).

http://dx.doi.org/10.1016/j.bjhh.2014.05.010

^{*} Corresponding author at: Universidade Federal do Triângulo Mineiro – UFTM, Central de Quimioterapia, Rua Getúlio Guarita, s/n, 38080-125 Uberaba, MG, Brazil.

^{1516-8484/© 2014} Associação Brasileira de Hematologia, Hemoterapia e Terapia Celular. Published by Elsevier Editora Ltda. All rights reserved.

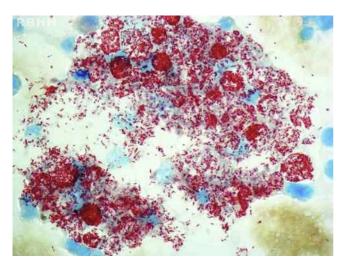

Figure 2 – Large cells (histiocytes) with their abundant cytoplasm filled with acid-fast bacilli (Mycobacterium leprae) in bone marrow (Fite-Faraco stain) magnification 1000×.

Conflicts of interest

The authors declare no conflicts of interest.

REFERENCES

- Singh N, Bhatia A, Lakra A, Arora VK, Bhattacharya SN. Comparative cytomorphology of skin, lymph node, liver and bone marrow in patients with lepromatous leprosy. Cytopathology. 2006;17:257–61.
- 2. Suster S, Cabello-Inchausti B, Robinson MJ. Non-granulomatous involvement of the bone marrow in lepromatous leprosy. Am J Clin Pathol. 1989;92:797–801.