

# HEMATOLOGY, TRANSFUSION AND CELL THERAPY

#### www.htct.com.br



## **Case Report**

# STAT5B::RARα-positive acute promyelocytic leukemia: Role of next generation sequencing in detection of a rare malignancy



# Indranil Dey <sup>a</sup>, Sushant Vinarkar <sup>b</sup> <sup>a,b,\*</sup>, Mayur Parihar <sup>a,b,c</sup>, Deepak Kumar Mishra <sup>a,b</sup>

<sup>a</sup> Department of Molecular Pathology, Molecular Genetics, Tata Medical Center, Kolkata, India

<sup>b</sup> Department of Laboratory Haematology, Tata Medical Center, Kolkata, India

<sup>c</sup> Department of Cytogenetics, Tata Medical Center, Kolkata, India

### ARTICLE INFO

Article history: Received 1 March 2024 Accepted 11 July 2024 Available online 14 November 2024

#### Introduction

Acute promyelocytic leukemia (APL) accounts for approximately 8–12 % of all acute myeloid leukemia (AML) cases.<sup>1</sup> The majority of APL patients harbor the canonical translocation t(15;17) (q22;q12–23) leading to promyelocytic leukemia::retinoic acid receptor alpha (*PML::RARa*) fusion transcripts. In fact, this hallmark translocation, present in >95 % of cases of APL, can be detected using cytogenetic and molecular diagnostic modalities such as karyotyping, fluorescence *in situ* hybridization (FISH), reverse transcription-polymerase chain reaction (RT-PCR) and next generation sequencing (NGS).<sup>2</sup> With the advent of all-trans retinoic acid (ATRA) and arsenic trioxide (Arsenic Trioxide) in 1988 and 1996, respectively, as cornerstone drugs in the management of classical APL, the cure rates have improved immensely and mortality rates have drastically decreased.<sup>3,4</sup>

\* Corresponding author.

E-mail address: sushant.vinarkar@tmckolkata.com (S. Vinarkar).

https://doi.org/10.1016/j.htct.2024.07.009

However, on rare occasions, morphologically and immunophenotypically diagnosed APL cases are associated with translocations other than the classic t(15;17). Such atypical APL cases may harbor translocations resulting in fusions between RAR $\alpha$  and genes such as PLZF, NuMA, NPM, and STAT5B.<sup>5-7</sup> Therapeutically, APL can be divided in two disease subtypes: the ATRA-responsive subtype, which includes RAR $\alpha$ fusions with PML, NPM1, NuMA, and others; and a ATRA-unresponsiveness subtype characterized by the presence of the ZBTB16::RAR $\alpha$  and STAT5B::RAR $\alpha$  fusions.<sup>8</sup> Patients with the ATRA-unresponsive variant exhibit dismal prognoses characterized by frequent relapses and recurrences.<sup>9,10</sup> Here we report a new case of STAT5B::RAR $\alpha$ -positive AML focusing on its diagnostic features and the important role of NGS in its definitive diagnosis.

#### **Case report**

A 42-year-old hypertensive and diabetic male presented to the hospital with complaints of severe weakness, decreased

2531-1379/© 2024 Associação Brasileira de Hematologia, Hemoterapia e Terapia Celular. Published by Elsevier España, S.L.U. This is an open access article under the CC BY license (http://creativecommons.org/licenses/by/4.0/).

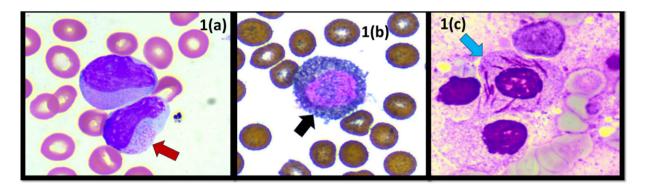

Figure 1–(a) Peripheral blood smear (PBS): blast/abnormal promyelocytes with salmon-pink cytoplasmic granules (red arrow). (b) PBS: blasts with strong cytochemical myeloperoxidase staining (black arrow - 40x). (c) Bone marrow aspirate: blasts with prominent Auer rods and faggot cells. (blue arrow - 40x).

appetite and loss of weight for three months. He also developed difficulty of vision in both eyes along with slurring of speech and right upper limb weakness for ten days. Upon examination, the patient was obese and hypertensive (blood pressure: 160/94 mmHg). He had moderate to marked pallor and mild splenomegaly.

His complete blood count upon evaluation showed a white blood cell count of  $42.2 \times 10^{3}/\mu$ L along with thrombocytopenia ( $63 \times 10^{3}/\mu$ L) and anemia (8.9 g/dL). A peripheral blood smear (PBS) revealed 76 % blast/abnormal promyelocyte/atypical monocytoid cells with many showing salmon-pink cytoplasmic granules and strong cytochemical myeloperoxidase staining (Figure 1). In addition, the patient's coagulation parameters were deranged with persistently prolonged partial thromboplastin time and hypofibrinogenemia.

Flow cytometric immunophenotyping performed on peripheral blood revealed 60 % blasts/ abnormal promyelocytes with high side scatter, dim CD45, showing expression of CD117, CD13, CD33, CD56, and cMPO and negativity for CD34, and HLA DR. The PBS morphology and immune-phenotyping were suggestive of a diagnosis of APL.

Following these findings, cytogenetic studies were performed with FISH for the PML-RAR $\alpha$  fusion gene using a dualcolor, dual-fusion probe (MetaSystem, Germany). The FISH result was negative. However, a weak breakpoint signal (one light green signal) was detected and therefore, FISH was again performed utilizing the RAR $\alpha$  break-apart probe (Kreatek, Leica, Amsterdam) which revealed an atypical RAR $\alpha$  rearrangement (1F1 G signal pattern-Figure 2). These findings hinted towards the possible presence of a variant RARA translocation. Qualitative RT-PCR for PML::RAR $\alpha$ , BCR1, BCR2 and BCR3 transcripts was also negative.

A bone marrow aspirate revealed a cellular marrow with 30 % myeloperoxidase positive blasts/ abnormal promyelocytes, many of which showed prominent Auer rods and occasional faggot cells (Figure 1). Overall, the bone marrow examination findings along with morphologic and immunophenotypic findings (absence of CD34 and HLA-DR) were consistent with APL.

As cytogenetic testing and RT-PCR was unable to pick up the variant RARA translocation, RNA and DNA sequencing was performed using the NGS-based comprehensive myeloid gene panel (Ion Torrent Oncomine Myeloid Research Assay<sup>®</sup>, ThermoFisher) assay. The Oncomine Myeloid Research Assay<sup>®</sup> is a targeted NGS panel which specifically detects relevant DNA mutations and RNA fusion transcripts associated with myeloid disorders and comprises 40 key DNA target genes and 29 driver genes in a broad fusion panel to cover all the major myeloid neoplasms. RNA sequencing (NGS) revealed a STAT5B::RAR $\alpha$  fusion transcript (6094 read-counts – Figure 2). Additionally, the DNA sequencing (NGS) showed the presence of a missense gain-of-function variant in exon 5 of the GATA2 gene (R362 G) [NM\_032638.5:c1084C>G;p. (Arg362Gly)] with a variant allele frequency of 43.75 %.

The patient was started on ATO along with prophylactic steroid and hydroxyurea. Seven days after admission, the patient suddenly developed lower gastrointestinal bleeding and respiratory distress for which an emergency tracheostomy was performed. His condition further deteriorated and he suffered multiple cardiac arrests and ultimately expired after repeated attempts at resuscitation.

#### Discussion

The signal transducer and activator of transcription 5B (STAT5B) gene is located on chromosome 17q21.2 and belongs to the Janus kinase (JAK)/STAT signaling pathway. It participates in intracellular signaling pathways, encodes transcription factors and regulates the proliferation and differentiation in hematopoiesis.<sup>11</sup> STAT5B::RAR $\alpha$  predominantly results from an inversion of 17p11.2 and 17q21.2 interstitial micro-deletion. Three different types of STAT5B::RAR $\alpha$  transcripts have been reported, with breakpoints occurring in exon 14, exon 15, or exon 16 of STAT5B and in exon 3 of the RAR $\alpha$  gene.<sup>12</sup> The resulting fusion leads to deregulation of the JAK/STAT5 signal transducing pathways in leukemic cells and might explain the unusual features of the STAT5B-RAR $\alpha$  APL variant.<sup>13</sup>

STAT5B also prevents further differentiation of hematopoietic cells together with the corepressor complex of deacetylase. This corepressor complex cannot be released by ATRA and this may explain the resistance of STAT5B::RAR $\alpha$  APL to ATRA. Few cases have been reported to show an initial

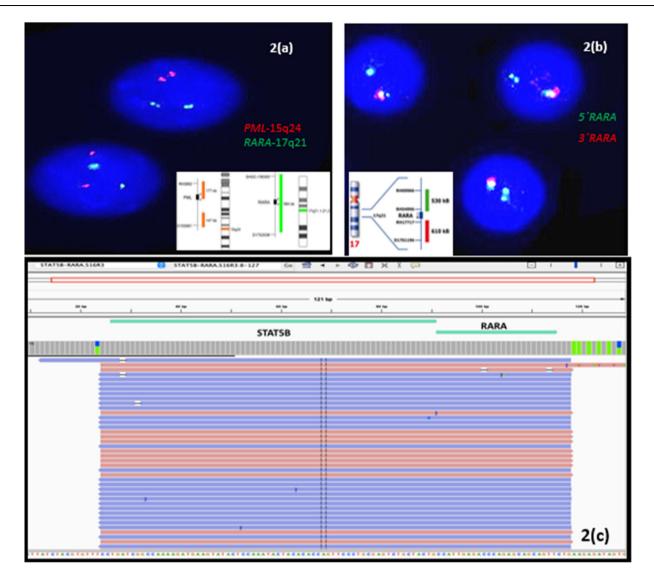

Figure 2–Cytogenetic and molecular genetic test findings. (a) Fluorescence in situ hybridization (FISH): PML::RARα dual color dual fusion probe: 2G2R - one weak green signal. (b) FISH:RARα break-apart probe: 1F1 G signal indicating deletion of areas distal to 3 of RARα gene (interphase nuclei). (c) Integrative Genomics Viewer (IGV v2.11.2) showing STAT5B::RARα gene fusion on Ion Torrent Oncomine Myeloid Research Assay<sup>®</sup> (NGS) performed using the Ion GeneStudio<sup>™</sup> S5 system.

response to ATRA and ATO, however relapse and extramedullary infiltration is common in most cases. Conventional combination chemotherapy (daunorubicin and cytarabine (Cytarabine)/idarubicin) also does not fare much better in these patients, so haemopoietic stem cell transplantation (HSCT) appears to be the only effective treatment according to documented reports.<sup>10</sup> The optimal timing for HSCT has been reported to be after achieving first complete remission (CR).

Resistance to the otherwise highly effective ATRA/ATO therapy makes it crucial to detect variant RARA gene partners in APL, especially since they are morphologically and immunophenotypically difficult to distinguish from the classic t(15;17)(q24.1;21.2) APL (PML::RAR $\alpha$  gene fusion).<sup>9</sup> In previously reported cases, most patients received ATRA alone (50 %) or in combination with ATO/chemotherapy (40 %) as first line treatment, however CR was achieved by only a fraction of these

patients (10 % monotherapy and 40 % combination therapy) after the first course. The CR rates are markedly reduced in STAT5B::RAR $\alpha$  APL as compared to classical PML::RAR $\alpha$  APL patients (35.3 % and 95 %, respectively). These cases also have higher relapse and mortality rates as compared to PML::RAR $\alpha$  APL (mortality rates: 47.1 % and 5 %, respectively). Infections, progressive disease, cerebral hemorrhage and transplant related complications were the most common causes of mortality.

Until now, only 17 cases of APL with STAT5B::RAR $\alpha$  have been reported worldwide, making this a very rare entity (Table 1). To the best of our knowledge, this is the first reported case from the Indian subcontinent. Most of the previously reported STAT5B::RAR $\alpha$  patients were middle aged (age range: 17–67 years with a mean age of 39 years). The majority of the patients were men, with women accounting for only two cases (11.76 %). More data is required to

#	Year of publication	Author's name	Age	Gender	WBC (x 10 <sup>9</sup> )	PLT (x 10 <sup>9</sup> )	Effective treatment	OS (months)
1	1996	Arnould C <sup>10</sup>	67	М	6.7	NA	None	NA
2	2008	Kusakabe M <sup>5</sup>	42	М	3.6	125	DA + Mit + VP16	21
3	2009	Iwanaga E <sup>11</sup>	41	М	77.8	95	ATRA + IA	17
4	2011	Jovanovic JV <sup>12</sup>	29	F	5.6	NA	ATRA + IA allo-BMT	15
5	2011	Qiao C <sup>13</sup>	32	М	3.8	282	FLAG allo-HSCT	-
6	2012	Chen H <sup>14</sup>	26	М	6.6	94	None	NA
7	2013	S. Strehl <sup>15</sup>	57	М	23.8	NA	DA+ gemtuzumab ozogamicin	18
8	2013	Strehl S <sup>15,16</sup>	17	М	2.8	NA	ATRA, IA, VP16	53
9	2015	Kluk MJ <sup>17</sup>	47	М	2.1	135	HSCT	9
10	2015	Wang YY <sup>18</sup>	22	М	2.3	125	None	9
11	2016	Lirong L <sup>19</sup>	49	М	19.7	24	ATRA + ATO + idarubicin IA - HHT + MD-Ara-C	>15
12	2017	Pessina C <sup>20</sup>	32	М	6.8	126	Allo-HSCT	12
13	2018	Zhang C <sup>21</sup>	28	F	1.95	196	None	2
14	2018	Wang A <sup>22</sup>	47	М	17.18	78	decitabine (Dacogen) + AA/IA	12
15	2019	Ciangola G <sup>23</sup>	47	М	1.6	229	FLAG-IA + ATRA	NA
16	2019	Peterson JF <sup>24</sup>	27	М	52	24	None	4 days
17	2020	Wang L <sup>25</sup>	62	М	1.83	54	ATRA ATO, idarubicin, decitabine (Dacogen) + CAG	8
18	2023	Present case	42	М	42.2	63	ATO + Hydrea + Steroids	7 days

OS, Overall survival; DA, Daunorubicin; Mit, Mitoxantrone; ATRA, all-trans retinoic acid; ATO, arsenic trioxide (Arsenic Trioxide); IA, Idarubicine; allo-BMT, Allogeneic bone marrow transplant; FLAG, Fludarabine, cytarabine (Cytarabine) and G-CSF; allo-HSCT, Allogeneic stem cell transplant; HHT, homoharringtonine; Ara-C, Cytosine arabinoside; CAG, cytarabine (Cytarabine), aclarubicin and G-CSF.

determine the significance of the age and gender distribution of these patients.

Due to the clinical urgency, it is justified to perform a comprehensive cytogenetic and molecular profiling of atypical APL patients utilizing PML::RAR $\alpha$  FISH, RARa BAP FISH and molecular tests such as RT-PCR and NGS-based assays to detect these cases promptly. NGS-based assays can be utilized to characterize most structural abnormalities throughout the genome with significantly improved accuracy and precision as compared to conventional cytogenetics and FISH tests.<sup>26</sup> NGS can effectively detect different RARA fusion partners such as PML, STAT5B, ADAMTS17, NUMA1, FIP 1L1, ZBTB16, PRKAR1A, BCOR, NPM1, TBL1XR1 and NABP1.

In addition to the STAT5B-RAR $\alpha$  fusion, a missense mutation in the GATA2 gene (R362 G) was detected in this patient. GATA2 mutations usually present as germline variants and have been known to predispose to AML and myelodysplastic syndromes.<sup>27</sup> GATA2 mutations have also been reported in *de novo* AML, especially in adult patients with biallelic CEBPA mutations.<sup>28</sup>

By advanced functional and expression studies, it has been documented that the GATA2 gene is excessively expressed in PML::RAR $\alpha$ -positive pre-leukemic cells. Furthermore, GATA2 gene variants are seen to be persistent in transformed APL cells. GATA2 gene somatic mutations have also been detected in APL patients during disease progression. The increased regulation of GATA2 may help to check the proliferation of PML:: RAR $\alpha$  positive leukemic cells, and consequently, inactivation of the GATA2 gene by mutation (and/or epigenetic silencing) may accelerate disease progression in APL and in other forms of AML.<sup>29</sup> Due to the demise of our patient, the germline mutation status of the GATA2 variant could not be ascertained. Measurable residual disease (MRD) monitoring has greatly improved therapeutic decision making in cases of PML-RAR $\alpha$ positive APL, however, data regarding MRD monitoring in patients with the STAT5B-RAR $\alpha$  rearrangement is very limited. In developing countries and in centers with limited resources, MRD monitoring of such rare entities becomes even more challenging. However, flow cytometry, FISH, RT-PCR and NGS-based techniques should be explored for MRD monitoring in these patients as this can help to better assess treatment response.

In conclusion, this case describes the significant clinical, diagnostic and therapeutic differences between STAT5B-RAR $\alpha$  t(17;17) and PML-RAR $\alpha$  t(15;17) fusion-positive APL and highlights the role of molecular diagnostics, cytogenetics and flow cytometry in the identification of this rare APL variant. It also demonstrates the valuable role of NGS-based assays in reaching a definite diagnosis of such a rare malignancy that warrants immediate treatment in order to avert mortality.

## **Conflicts of interest**

The authors declare no conflicts of interest.

REFERENCES

- Cingam SR, Koshy NV. Acute promyelocytic leukemia [Updated 2022 Jun 27]. StatPearls [Internet]. Treasure Island (FL): StatPearls Publishing; 2022.
- 2. Grimwade D, Biondi A, Mozziconacci MJ, Hagemeijer A, Berger R, Neat M, et al. Characterization of acute promyelocytic leukemia cases lacking the classic t(15;17): results of the

European Working Party. Groupe Français de Cytogénétique Hématologique, Groupe de Français d'Hematologie Cellulaire, UK Cancer Cytogenetics Group and BIOMED 1 European Community-Concerted Action "Molecular Cytogenetic Diagnosis in Haematological Malignancies". Blood. 2000;96(4):1297–308.

- 3. Huang ME, Ye YC, Chen SR, Chai JR, Lu JX, Zhoa L, et al. Use of all-trans retinoic acid in the treatment of acute promyelocytic leukemia. Blood. 1988;72(2):567–72.
- 4. Chen GQ, Zhu J, Shi XG, Ni JH, Zhong HJ, Si GY, et al. In vitro studies on cellular and molecular mechanisms of arsenic trioxide (As2O3) in the treatment of acute promyelocytic leukemia: as2O3 induces NB4 cell apoptosis with downregulation of Bcl-2 expression and modulation of PML-RAR alpha/PML proteins. Blood. 1996;88(3):1052–61.
- Kusakabe M, Suzukawa K, Nanmoku T, Obara N, Okoshi Y, Mukai HY, et al. Detection of the STAT5B-RARA fusion transcript in acute promyelocytic leukemia with the normal chromosome 17 on G-banding. Eur J Haematol. 2008;80(5):444–7. https://doi.org/10.1111/j.1600-0609.2008.01042.x.
- Tomita A, Kiyoi H, Naoe T. Mechanisms of action and resistance to all-trans retinoic acid (ATRA) and arsenic trioxide (As2O 3) in acute promyelocytic leukemia. Int J Hematol. 2013;97(6):717–25. https://doi.org/10.1007/s12185-013-1354-4.
- Zhang XW, Yan XJ, Zhou ZR, Yang FF, Wu ZY, Sun HB, et al. Arsenic trioxide controls the fate of the PML-RARalpha oncoprotein by directly binding PML. Science. 2010;328(5975):240–3. https://doi.org/10.1126/science.1183424. Erratum in: Science. 2010 May 21;328(5981):974.
- Mistry AR, Pedersen EW, Solomon E, Grimwade D. The molecular pathogenesis of acute promyelocytic leukaemia: implications for the clinical management of the disease. Blood Rev. 2003;17(2):71–97. https://doi.org/10.1016/s0268-960x(02)00075-9.
- Adams J, Nassiri M. Acute promyelocytic leukemia: a review and discussion of variant translocations. Arch Pathol Lab Med. 2015;139(10):1308–13. https://doi.org/10.5858/arpa.2013-0345-RS.
- Arnould C, Philippe C, Bourdon V, Grégoire MJ, Berger R, Jonveaux P. The signal transducer and activator of transcription STAT5b gene is a new partner of retinoic acid receptor alpha in acute promyelocytic-like leukaemia. Hum Mol Genet. 1999;8(9):1741–9. https://doi.org/10.1093/hmg/8.9.1741.
- 11. Iwanaga E, Nakamura M, Nanri T, Kawakita T, Horikawa K, Mitsuya H, et al. Acute promyelocytic leukemia harboring a STAT5B-RARA fusion gene and a G596 V missense mutation in the STAT5B SH2 domain of the STAT5B-RARA. Eur J Haematol. 2009;83:499–501.
- 12. Jovanovic JV, Rennie K, Culligan D, Peniket A, Lennard A, Harrison J, et al. Development of real-time quantitative polymerase chain reaction assays to track treatment response in retinoid resistant acute promyelocytic leukemia. Front Oncol. 2011;1:35.
- 13. Qiao C, Zhang SJ, Chen LJ, Miao KR, Zhang JF, Wu YJ, et al. Identification of the STAT5BRARalpha fusion transcript in an acute promyelocytic leukemia patient without FLT3, NPM1, c-Kit and C/EBPalpha mutation. Eur J Haematol. 2011;86:442–6.
- 14. Chen H, Pan J, Yao L, Wu L, Zhu J, Wang W, et al. Acute promyelocytic leukemia with a STAT5b-RARalpha fusion transcript defined by array-CGH, FISH, and RT-PCR. Cancer Genet. 2012;205:327–31.
- **15.** Strehl S, Konig M, Boztug H, Cooper BW, Suzukawa K, Zhang SJ, et al. All-trans retinoic acid and arsenic trioxide resistance

of acute promyelocytic leukemia with the variant STAT5B-RARA fusion gene. Leukemia. 2013;27:1606–10.

- 16. Strehl S, König M, Boztug H, Escoda L, García-Pérez MJ, Mariz J, et al. All-trans retinoic acid and arsenic trioxide resistance of acute promyelocytic leukemia with the variant STAT5B-RARA fusion gene. Leukemia. 2013;27:1606–10.
- 17. Kluk MJ, Abo RP, Brown RD, Kuo FC, Dal Cin P, Pozdnyakova O, et al. Myeloid neoplasm demonstrating a STAT5B-RARA rearrangement and genetic alterations associated with all-trans retinoic acid resistance identified by a custom next generation sequencing assay. Cold Spring Harb Mol Case Stud. 2015;1: a000307.
- Wang YY, Hao J, Liu ZY, Weng XQ, Sheng Y, Jiang CL, et al. Novel STAT5B–RARA fusion transcript in acute promyelocytic leukemia: identification and treatment response. Leuk Lymphoma. 2015;56:2731–4.
- 19. Lirong L, Suning C, Junfeng T, Shi P, Chen K, Gao D, et al. Acute promyelocytic leukemia with stat5b- RAR(fusion gene: a case report and literatures review. Zhonghua Xue Ye Xue Za Zhi. 2016;37:68–70.
- 20. Pessina C, Basilico C, Genoni A, Meroni E, Elli L, Granata P, et al. A new acute myeloid leukemia case with STAT5B-RARA gene fusion due to 17q21.2 interstitial deletion. Leuk Lymphoma. 2017;58:1977–80.
- Zhang C, Wang Y, Liu B, Gong B, Gong X, Liu Y, et al. Clinical characteristics of acute promyelocytic leukemiawith the STAT5B-RARA fusion gene. Blood Cells Mol Dis. 2018;69:71–3.
- 22. Wang A, Cai X, Qiang P, Duan Q. Successful treatment of a patient with acute promyelocytic leukemia with a STAT5B/ RARA fusion gene using decitabine. Leuk Lymphoma. 2018;59:763–5.
- 23. Ciangola G, Gurnari C, Paterno G, Mirabile M, Angelini M, Lavorgna S, Ottone T, Travaglini S, et al. STAT5b-RARa-positive acute myeloid leukemia: diagnostic and therapeutic challenges of a rare AML subtype. Leuk Res. 2019;78:21–3. https:// doi.org/10.1016/j.leukres.2019.01.004.
- Peterson JF, He RR, Nayer H, Cuevo RS, Smadbeck JB, Vasmatzis G, et al. Characterization of a rarely reported STAT5B/RARA gene fusion in a young adult with newly diagnosed acute promyelocytic leukemia with resistance to ATRA therapy. Cancer Genet. 2019;237:51–4. https://doi.org/10.1016/j.cancergen.2019.06.007.
- 25. Wang L., Yan X., He J. Does acute promyelocytic leukemia patient with the STAT5B/RAR $\alpha$  fusion gene respond well to decitabine?: a case report and literature review. Medicine. 2020;99(43):e22923. doi: 10.1097/MD.00000000022923.
- Zhang X, Sun J, Yu W, Jin J. Current views on the genetic landscape and management of variant acute promyelocytic leukemia. Biomark Res. 2021;9:33. https://doi.org/10.1186/s40364-021-00284-x.
- Hahn CN, Chong CE, Carmichael CL, Wilkins EJ, Brautigan PJ, Li XC, et al. Heritable GATA2 mutations associated with familial myelodysplastic syndrome and acute myeloid leukemia. Nat Genet. 2011;43(10):1012–7. https://doi.org/10.1038/ng.913.
- 28. Green CL, Tawana K, Hills RK, Bödör C, Fitzgibbon J, Inglott S, et al. GATA2 mutations in sporadic and familial acute myeloid leukaemia patients with CEBPA mutations. Br J Haematol. 2013;161:701–5.
- 29. Katerndahl CDS, Rogers ORS, Day RB, Cai MA, Rooney TP, Helton NM, et al. Tumor suppressor function of Gata2 in acute promyelocytic leukemia. Blood. 2021;138(13):1148–61. https:// doi.org/10.1182/blood.2021011758.